

Journal of Pediatric Sciences

Spontaneous rupture of congenital hydrocephalous: a rare complication

Anuj Dhyani, Suresh Goyal

Journal of Pediatric Sciences 2016;8:e253

How to cite this article:

Dhyani A, Goyal S. Spontaneous rupture of congenital hydrocephalous: a rare complication. Journal of Pediatric Sciences. 2016;8:e253

Familiar periventricular nodular heterotopia in a 1year old female child

Anuj Dhyani, Suresh Goyal

Department of pediatrics, Ravindra Nath Tagore Medical College, India

Abstract:

Hydrocephalous represents a diverse group of conditions that result from impaired circulation and/or absorption of CSF, or in rare circumstances, from increased production of CSF by choroid plexus papilloma. Hydrocephalous could be classified as communicating and non communicating. Hydrocephalous resulting from obstruction within ventricular system is called obstructive or non communicating hydrocephalous whereas that resulting from obliteration of subarachanoid cisterns or malfunction of arachanoid villi is called communicating or non obstructive hydrocephalous. Both forms can be congenital or acquired. The first surgical treatment reported in literature was performed by Hippocrates in 5th century B.C., who punctured the lateral ventricle in a patient with obstructive HC. Several procedures and devices have been developed since then, such as external ventricular drainage, external lumbar drainage, repeated lumbar puncture, Ommaya reservoir insertion, or ventriculosubgaleal diversion, ventriculoperitoneal and ventriculoatrial shunts. In untreated cases, head size may continue to increase. Spontaneous external rupture of hydrocephalous is rare presentation. Very few cases have been reported till date.

Keywords: hydrocephalous, external spontaneous rupture

Corresponding author: Anuj Dhyani, Department of pediatrics, Ravindra Nath Tagore Medical College, India
e-mail: anujdhyani@yahoo.co.in

Sirs,

Hydrocephalous represents a diverse group of conditions that result from impaired circulation and/or absorption of CSF, or in rare circumstances, from increased production of CSF by choroid plexus papilloma (1). Hydrocephalous could be classified as communicating and non communicating. Hydrocephalous resulting from obstruction within ventricular system is called obstructive or non communicating hydrocephalous whereas that resulting from obliteration of subarachanoid cisterns or malfunction of arachanoid villi is called communicating or non obstructive hydrocephalous. Both forms can be congenital or acquired (2). The first surgical treatment reported in literature was performed by Hippocrates in 5th century B.C., who punctured the lateral ventricle in a patient with obstructive HC (3). Several procedures and devices have

been developed since then, such as external ventricular drainage, external lumbar drainage, repeated lumbar puncture, Ommaya reservoir insertion, or ventriculosubgaleal diversion, ventriculoperitoneal and ventriculoatrial shunts (4).

Clinical features of hydrocephalous will depend upon age of onset, nature of lesion and duration and rate of increase of intracranial pressure. In infants, these include increased rate of head growth, wide open bulging fontanelles, dilated scalp veins, irritability, vomiting, poor feeding, setting-sun eye sign, spasticity, brisk tendon reflex, clonus and babinski sign. In neglected cases, head size may continue to increase. Spontaneous external rupture of hydrocephalous is rare presentation. Very few cases have been reported till date (5-8).



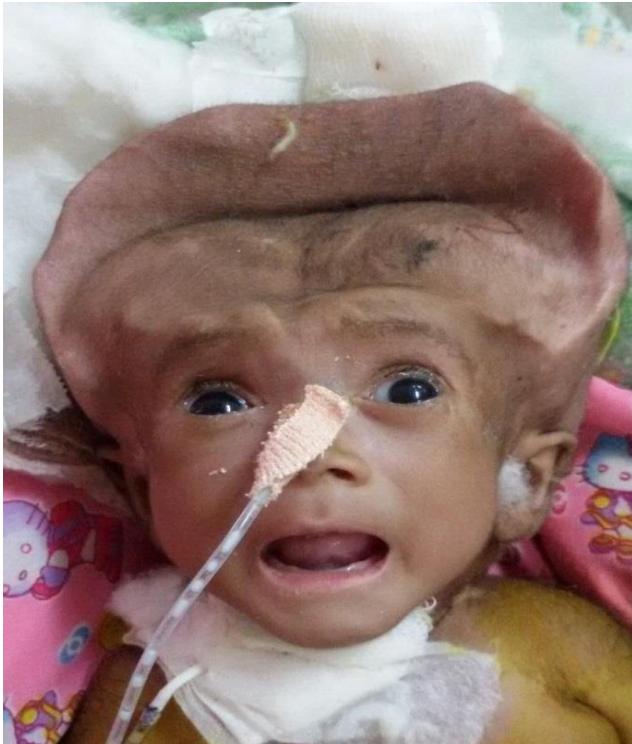

Figure 1. Ruptured hydrocephalous with overlapping of skull bones and sun setting eyes.

A 7 month old female child, born at term out of non consanguineous marriage through normal vaginal delivery at home. The child presented to our institution with complaints of progressive increase in head size since birth with vomiting since last 4 days and leaking of fluid from occiput with rapid reduction of head size with collapse of skull bones since 2 days. Parents had noticed unusually large head size when child was around of 15 days of age. CT of head done at that time showed Aqueductal stenosis. Surgery was advised but was not done due to financial reasons. On examination, there was overlapping of skull bones and CSF leak was present at occiput (Figure 1). The child was temperature of 97.6 F, heart rate of 168/minute with feeble pulses, respiratory rate was 46/minute There was hypotonia with grade 2 power in all 4 limbs. Complete blood count showed hemoglobin of 9.8 g, leucocyte count of 18,200/mm³ with 84% polymorphs. There was no improvement after fluid resuscitation and vasopressors were added. Broad spectrum antibiotics were added but the

child succumbed within 4 hours of hospital admission.

In hydrocephalus, increased pressure in ventricular system leads to enlargement of head size. This enlargement occurs at the expense of cortical mantle initially and hence cortical thinning is a common associated finding. In neglected cases, further increase occurs at the expense of skin and subcutaneous tissue. Due to weight of the oversized head, infant is unable to hold his neck and is kept supine for most part of the day, pressure necrosis of skin of occiput increased risk of external rupture of already compromised area. Spontaneous rupture is very unusual presentation. Amongst the 4 previously reported cases three are from India (5-8). Another interesting point to note is that all except one of those reported were females, due to cultural neglect of female gender.

References

1. Kinsman S L, Johnston MV. Chapter 591.11. Hydrocephalus. Nelson textbook of Pediatrics, 20th edition. . Kliegman, Stanton, St Geme, Schor. Elsevier publications:2814-17.
2. Oi S: Classification and definition of hydrocephalus—origin, controversy and assignment of the terminology. In: Cinalli G, Sainte-Rose C, Maixner W, eds. Pediatric Hydrocephalus. 2005:95-112
3. Lifshutz JI, Johnson WD: History of hydrocephalus and its treatments. Neurosurg Focus 11:E1, 2001.
4. Stagno V, Navarrete E, Mirone G, Esposito F. Management of Hydrocephalus Around the World. World Neurosurg. 2013 79, 2S:S23.e17-S23.e20
5. Garg K, Gurjar HK, Singh PK, Satyarthee GD, Singh M, Chandra PS: Spontaneous rupture of hydrocephalic head. Neurol India 2013;61: 556–558
6. Mishra SS, Mohanta I, Panigrahi S, Behera SK: Spontaneous rupture of a

- neglected huge hydrocephalic head. *J Pediatr Neurosci* 2014; 9: 203–204.
7. Ezechukwu CC, Egbonu I, Chukwuka JO, Okoli CC: Spontaneous rupture of a massive hydrocephalus resulting in head collapse. *Niger J Clin Pract* 2002; 5: 148–149.
 8. Tripathi M, Padwal AD, Pandit BS. Unusual complication of neglected hydrocephalous: Spontaneous rupture with growing bone fracture. *Pediatr Neurosurg* 2014–15;50:281–285